ANATOMY

The Most Comprehensive All-In-One Anatomy Reference

Skeleton Anterior



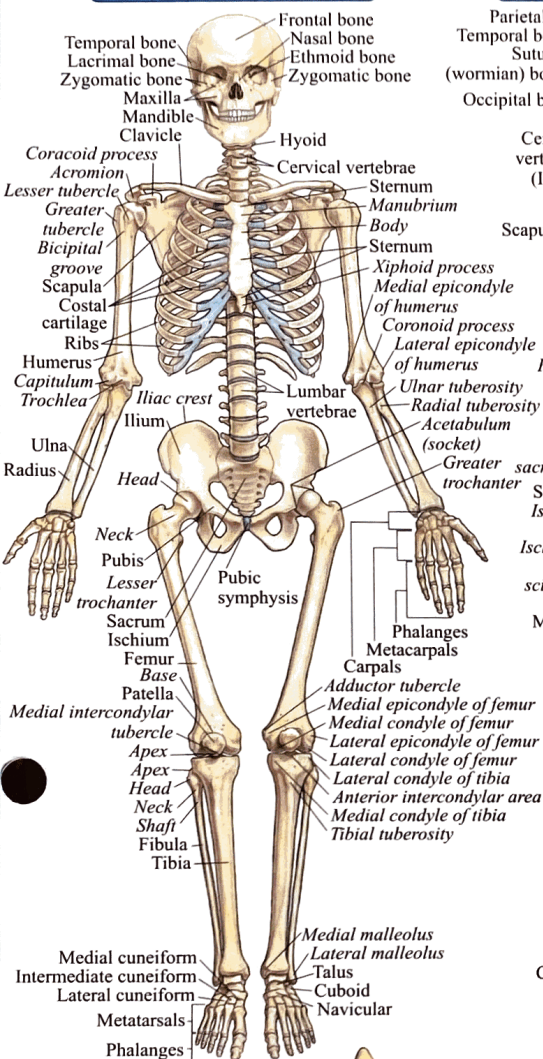

Skeleton Lateral



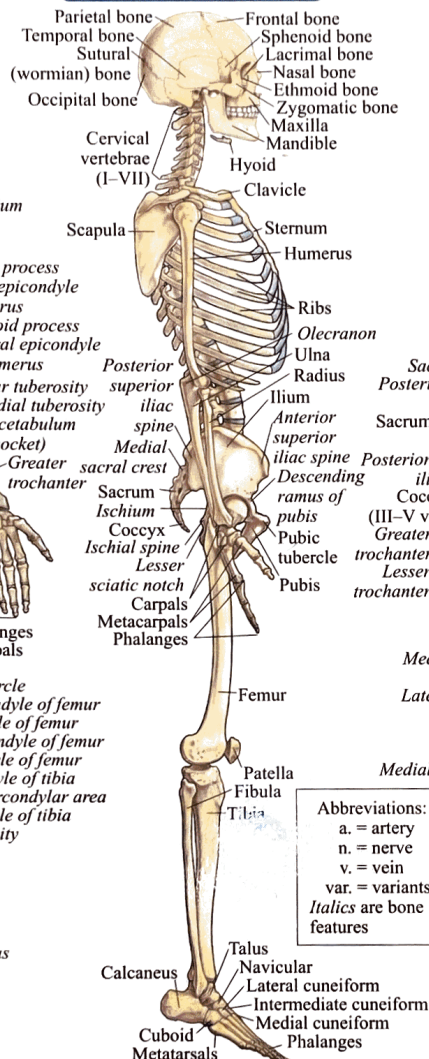

Skeleton Posterior

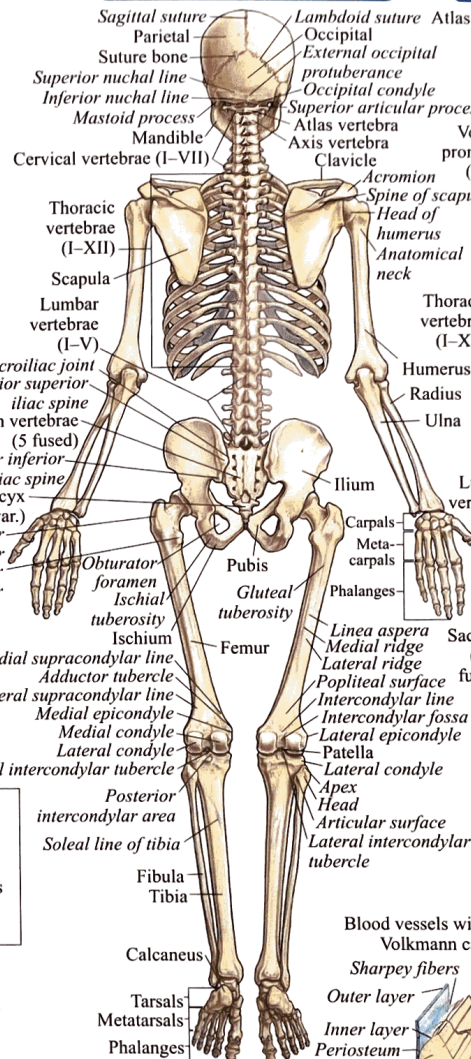

Vertebral Column

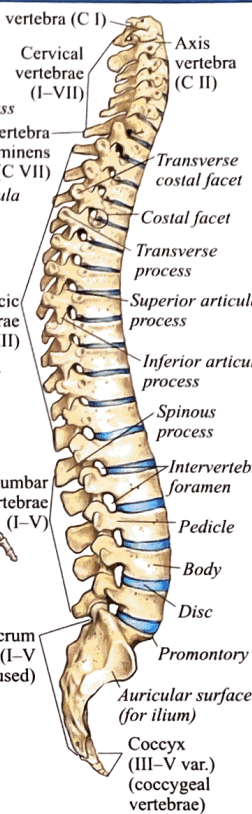

Abbreviations:
 a. = artery
 n. = nerve
 v. = vein
 var. = variants
Italics are bone features

Bone Structure



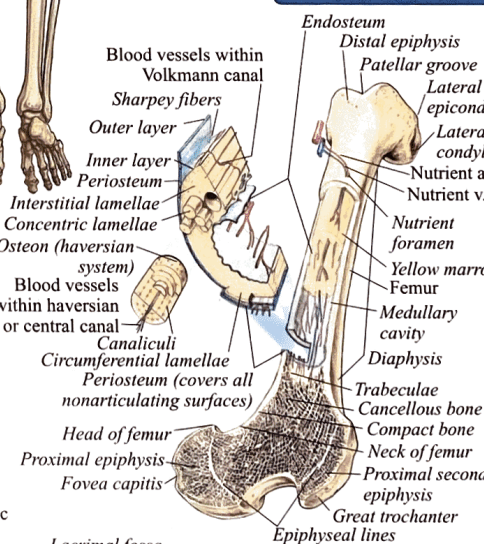

Vertebrae



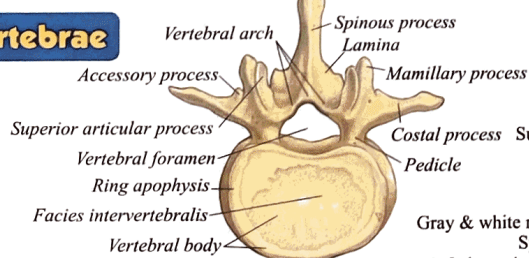

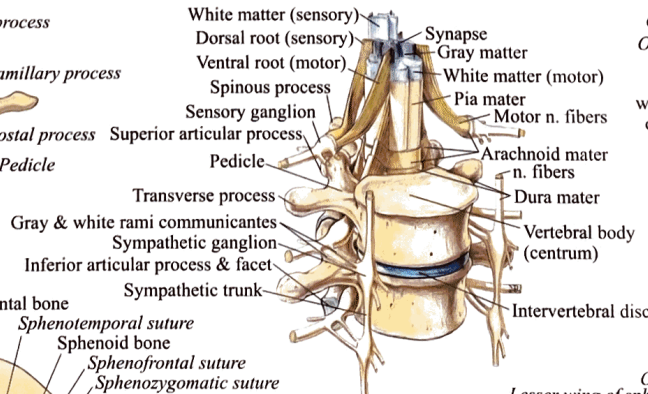

Spinal Cord



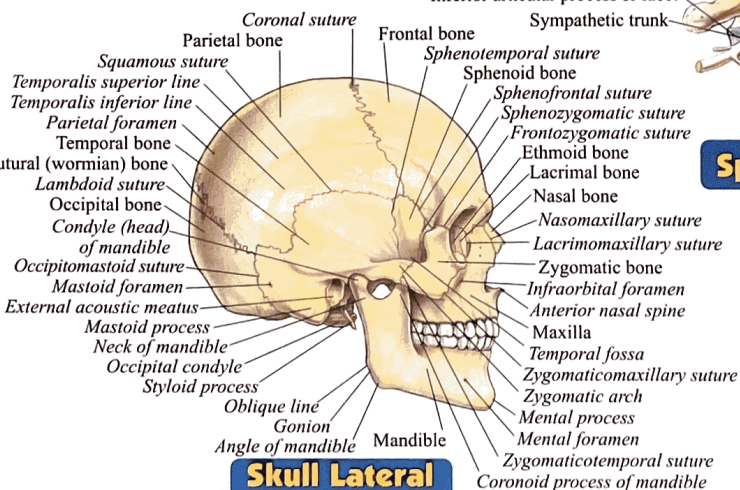

Skull Lateral



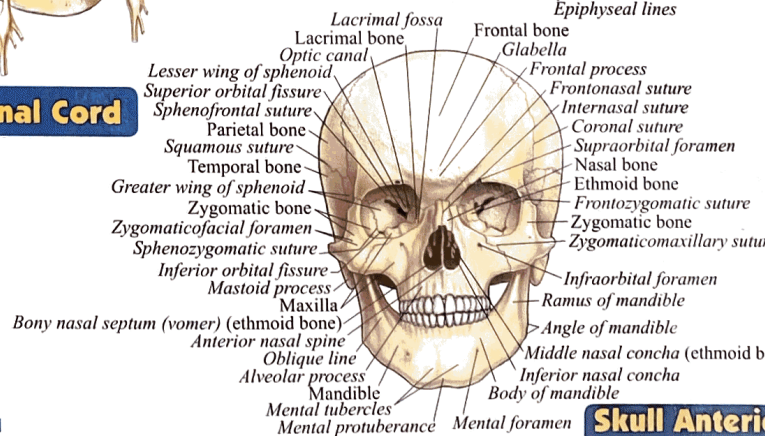

Skull Anterior