Penile anatomy

Anatomy of the penis

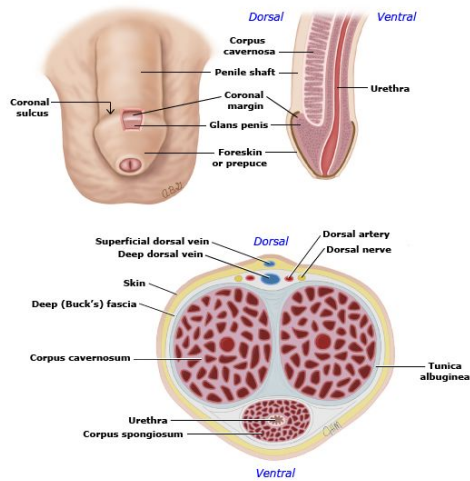

Normal testicular anatomy



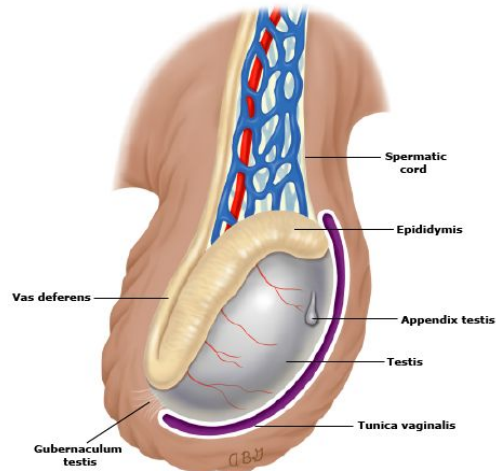

© 2020 UpToDate, Inc. and/or its affiliates. All Rights Reserved.

Torsion of spermatic cord

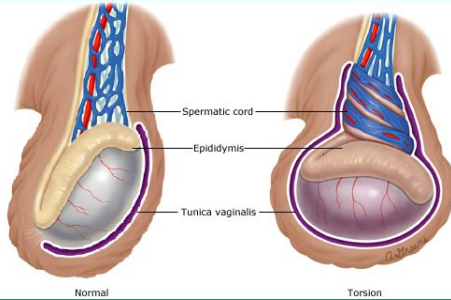

Abnormality of testicular fixation permits torsion of spermatic vessels with subsequent infarction of the gonad.

Graphic 77468 Version 2.0

AR-UI-KU-SEEIJ.

Without Varicocele



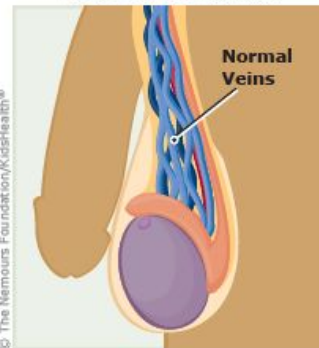

With Varicocele



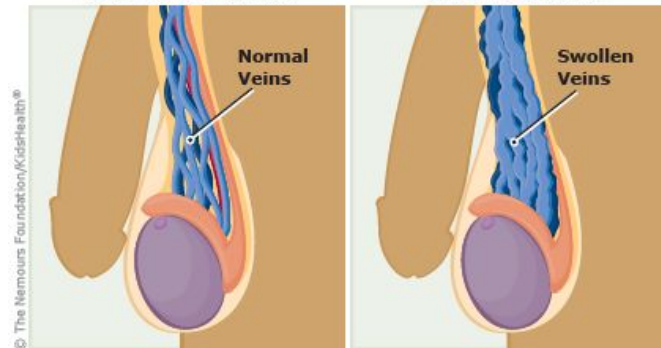

Anatomy of the testicular appendages

