Nasopharynx anatomy

Anatomy of the medial nasal wall



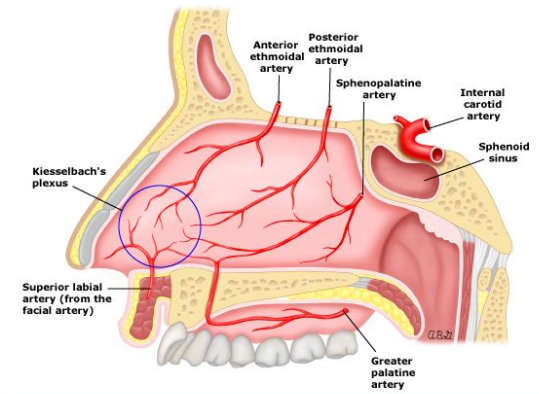

Blood supply to the nasal septum, demonstrating Kiesselbach's plexus.

