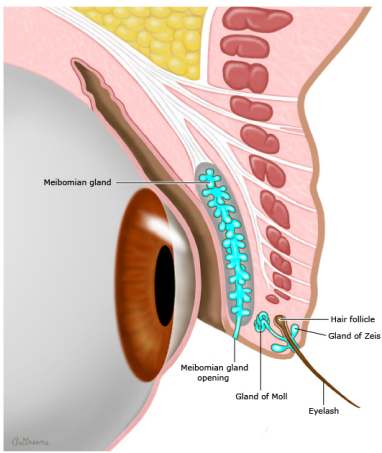
Stye



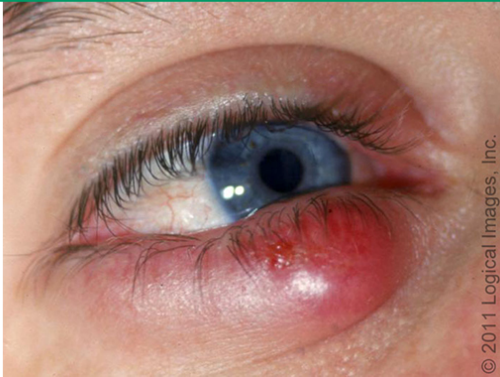

Hordeolum / Stye



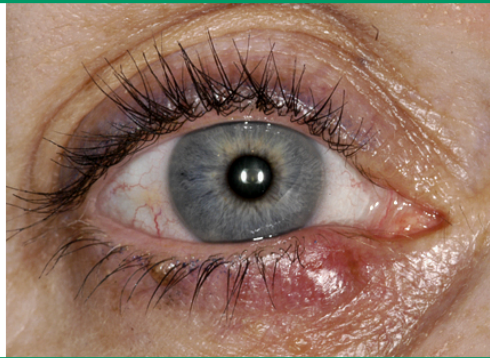

Acute plugging of a meibomian gland and associate inflammation results in a tender, red bump seen in the medial lower lid.

Chalazion



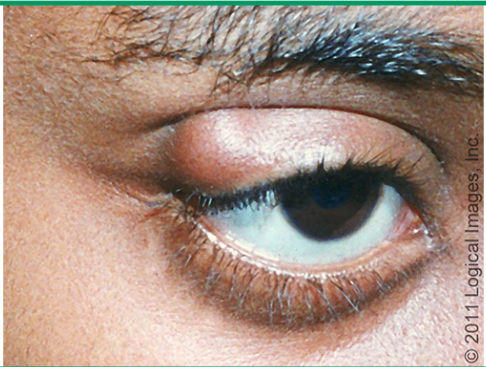

A nodular lesion is present on the upper eyelid.

Chalazion



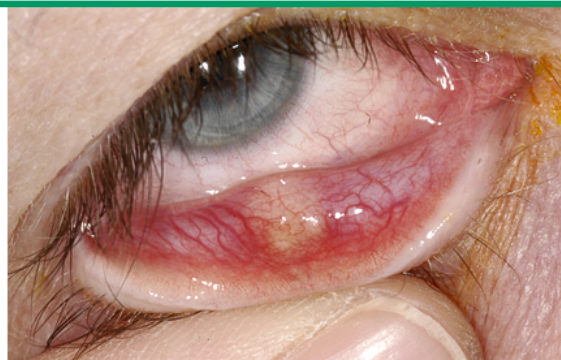

Milia



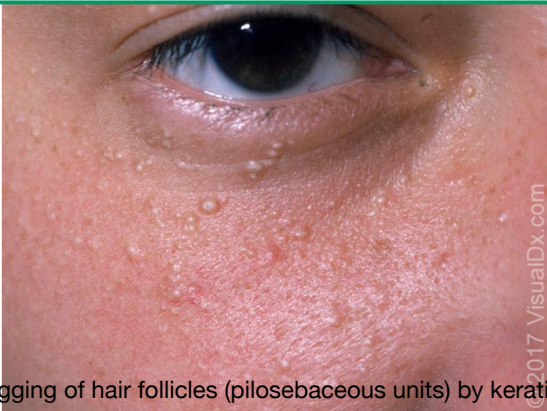

plugging of hair follicles (pilosebaceous units) by keratin