Ear Cross Section

Cochlea
EarNose
Cross SectionCochlear
Cross SectionInner Ear
OssiclesEar
PartsCross Section
of Human Ear

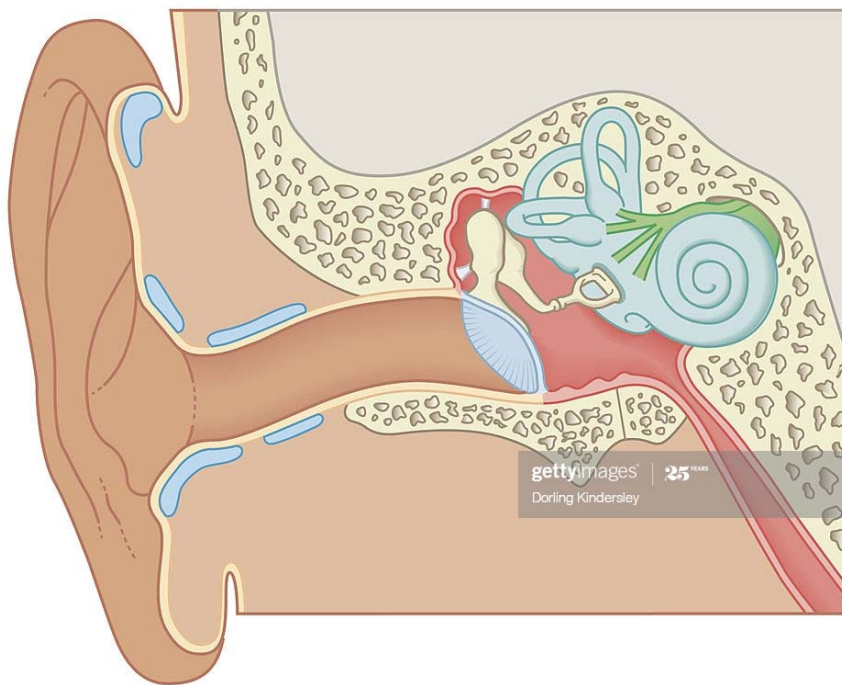

141527350

Visual Search

Save

Share

More



Cross Section Biomedical Illustration Of The Anatomy Of ...

Getty Images | 1024 x 890 jpeg

[Visit site](#)
[Pages](#)
[Image sizes](#)

Image may be subject to copyright.

Similar images



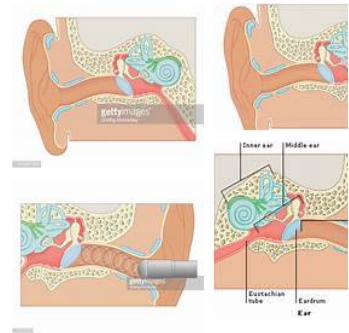

Related searches



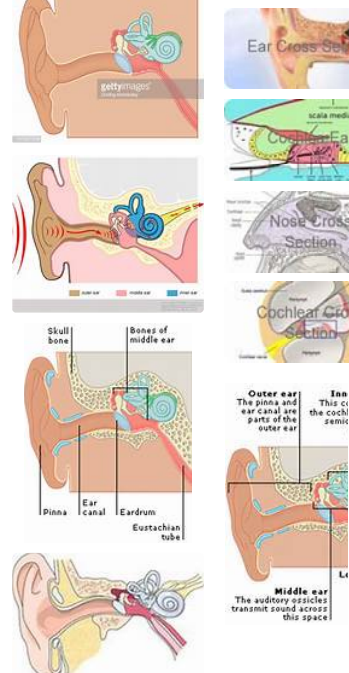

Outer ear
The pinna and ear canal are parts of the outer ear

Inner ear
This is the cochlea

Middle ear
The auditory ossicles transmit sound across this space

Eustachian tube

Skull bone

Bones of middle ear

Pinna

Ear canal

Eardrum

Eustachian tube

Cochlea

Vestibular system

Stapes

Incus

Malleus

Skull bone

Bones of middle ear

Pinna

Ear canal

Eardrum

Eustachian tube

Cochlea

Vestibular system

Stapes

Incus

Malleus

Skull bone

Bones of middle ear

Pinna

Ear canal

Eardrum

Eustachian tube

Cochlea

Vestibular system

Stapes

Incus

Malleus

Skull bone

Bones of middle ear

Pinna

Ear canal

Eardrum

Eustachian tube

Cochlea

Vestibular system

Stapes

Incus

Malleus

Skull bone

Bones of middle ear

Pinna

Ear canal

Eardrum

Eustachian tube

Cochlea

Vestibular system

Stapes

Incus

Malleus

Skull bone

Bones of middle ear

Pinna

Ear canal

Eardrum

Eustachian tube

Cochlea

Vestibular system

Stapes

Incus

Malleus

Skull bone

Bones of middle ear

Pinna

Ear canal

Eardrum

Eustachian tube

Cochlea

Vestibular system

Stapes

Incus

Malleus

Skull bone

Bones of middle ear

Pinna

Ear canal

Eardrum

Eustachian tube

Cochlea

Vestibular system

Stapes

Incus

Malleus

Skull bone

Bones of middle ear

Pinna

Ear canal

Eardrum

Eustachian tube

Cochlea

Vestibular system

Stapes

Incus

Malleus

Skull bone

Bones of middle ear

Pinna

Ear canal

Eardrum

Eustachian tube

Cochlea

Vestibular system

Stapes

Incus

Malleus

Skull bone

Bones of middle ear

Pinna

Ear canal

Eardrum

Eustachian tube

Cochlea

Vestibular system

Stapes

Incus

Malleus

Skull bone

Bones of middle ear

Pinna

Ear canal

Eardrum

Eustachian tube

Cochlea

Vestibular system

Stapes

Incus

Malleus

Skull bone

Bones of middle ear

Pinna

Ear canal

Eardrum

Eustachian tube

Cochlea

Vestibular system

Stapes

Incus

Malleus

Skull bone

Bones of middle ear

Pinna

Ear canal

Eardrum

Eustachian tube

Cochlea

Vestibular system

Stapes

Incus

Malleus

Skull bone

Bones of middle ear

Pinna

Ear canal

Eardrum

Eustachian tube

Cochlea

Vestibular system

Stapes

Incus

Malleus

Skull bone

Bones of middle ear

Pinna

Ear canal

Eardrum

Eustachian tube

Cochlea

Vestibular system

Stapes

Incus

Malleus

Skull bone

Bones of middle ear

Pinna

Ear canal

Eardrum

Eustachian tube

Cochlea

Vestibular system

Stapes

Incus

Malleus

Skull bone

Bones of middle ear

Pinna

Ear canal

Eardrum

Eustachian tube

Cochlea

Vestibular system

Stapes

Incus

Malleus

Skull bone

Bones of middle ear

Pinna

Ear canal

Eardrum

Eustachian tube

Cochlea

Vestibular system

Stapes

Incus

Malleus

Skull bone

Bones of middle ear

Pinna

Ear canal

Eardrum

Eustachian tube

Cochlea

Vestibular system

Stapes

Incus

Malleus

Skull bone

Bones of middle ear

Pinna

Ear canal

Eardrum

Eustachian tube

Cochlea

Vestibular system

Stapes

Incus

Malleus

Skull bone

Bones of middle ear

Pinna

Ear canal

Eardrum

Eustachian tube

Cochlea

Vestibular system

Stapes

Incus